# **Osteomesh**<sup>®</sup>

Structural support in cranial floor reconstruction

# Introduction

The discipline of skull base surgery has significantly improved over the past three decades owing to the advent of sophisticated reconstructive surgical procedures. The medical community can now smoothly excise tumors that were considered non-removable or partially excisable before. The new regimes also tend to reduce the risks of severe complications. The cranial floor, also known as the base of the skull, is in the inferior region of the skull and is further divided into endocranium and calvaria. Skull base reconstruction is a complex process requiring constant separation of the contents present in the cranium from those in the extracranial regions <sup>[1]</sup>.

Skull base surgery is advised when the patient is diagnosed with cysts, infectious growths, noncancerous meningiomas, pituitary tumors, or abnormal growth near the pituitary gland <sup>[2]</sup>. It is also needed to manage veins or arteries that have been linked abnormally. Moreover, treatment of cerebrospinal-fluid fistulas, trigeminal neuralgia, and cerebral aneurysm also require skull base surgery <sup>[3, 4]</sup>.

Skull base surgery can be categorized into two approaches: minimally invasive endoscopic surgery or open skull base surgery. Where possible, minimally invasive endoscopic surgery is usually preferred. However, the choice of surgery depends upon the nature of the growth to be excised and its site of occurrence. For advanced-stage tumors, open skull base surgery is usually adopted. Differences between endoscopic <sup>[4]</sup> and traditional (open) skull base surgery <sup>[5]</sup> are indicated in the table below.

| Characteristics         | Endoscopic  | Open                            |
|-------------------------|---|---------------------------------|
| Surgical approach       | Trans-nasal   Image: Constraint of the second secon | Incisions in the face and skull |
| Incision size           | Small   | Large                           |
| Extent of bone drilling | Less  | More                            |

# Skull base surgery: Reconstruction of the cranial floor

After the barrier between cerebrospinal fluid (CSF) and the sino-nasal cavity has achieved 'watertight' closure, bony reconstruction of the cranial floor may be required to provide structural support and prevent tissue prolapse<sup>[6]</sup>. Among the various reconstruction material options available, most of them are non-absorbable (e.g. titanium, polyethylene) while the absorbable versions are predominantly bone grafts of collagen-based grafts. The table below summarizes the benefits and limitations of various materials that can be used for repair.

| Characteristics   | Osteomesh® | Bone graft            | Soft tissue graft          | Other synthetic grafts               |
|---|------------|-----------------------|----------------------------|--------------------------------------|
| Rate of bioresorption vs. bone growth                           | +++        | + + + <sup>[7]</sup>  | + + <sup>[8]</sup>         | +<br>(non-absorbable) <sup>[9]</sup> |
| Ease of handling  | +++        | + [7]                 | + + + <sup>[8]</sup>       | + + + <sup>[9, 10]</sup>             |
| Structural stability<br>upon contact with<br>blood, bone marrow | +++        | + + + [11]            | + [4]                      | + + <sup>[4]</sup>                   |
| Material strength   | + +        | + + + <sup>[12]</sup> | + <sup>[9]</sup>           | + + <sup>[9]</sup>                   |
| Availability  | +++        | + [7]                 | + + + <sup>[10]</sup>      | + + + <sup>[10]</sup>                |
| Rate of complication  | 0.01%      | 23.6% <sup>[13]</sup> | 31-35% <sup>[14, 15]</sup> | 35% <sup>[16]</sup>                  |

## Osteomesh<sup>®</sup>: Providing structural support for cranial floor reconstruction

In order to provide sufficient support to the cranial floor, the reconstruction material should exhibit sufficient strength while being flexible, particularly when an endoscopic repair is performed. Osteomesh<sup>®</sup> is a structural support mesh 3D printed via fused-deposition modeling (FDM). This technique confers an interconnected honeycomb-like microstructure that has been proven to enable bone and vessel ingrowth <sup>[17]</sup>. Made of polycaprolactone (PCL), the Osteomesh<sup>®</sup> combines flexibility and rigidity to enhance usability while retaining sufficient strength to function as a support mesh. It can be trimmed into any required shape with a pair of surgical scissors. In addition, it can be rolled-up and delivered through a small channel, making it compatible with minimally invasive procedures. The illustration below demonstrates the technique of deploying the Osteomesh.

# Insert Osteomesh® Osteomesh® deployed Packing with grafts Rolled-up to deploy trans-nasal Unfolded to deploy flat, blood retention in the pores Combined with grafts Image: C

## ILLUSTRATION OF SURGICAL TECHNIQUE OF DEPLOYING THE OSTEOMESH®



Osteomesh<sup>®</sup> has been clinically applied over the past 15 years, with an overall complication rate of 0.01%. In contrast to Gelfoam, collagen, and other similar grafts that are highly soft and pliable, Osteomesh<sup>®</sup> retains its structure stability upon interaction with bodily fluids such as blood and bone marrow, with the added ability to retain blood and bone marrow in its pore structure. This is an important feature to support *in situ* tissue regeneration. Osteomesh<sup>®</sup> is bioresorbable and has been demonstrated to delay or reduce associated complications <sup>[18]</sup>.

Based on the collective clinical experience (25 cases), representative evidence of successful cranial floor reconstruction is presented below. In 3 different cases, the Osteomesh was used in the repair of the cranial floor. Consistently across these 3 cases, evidence of bone formation can be observed whether through scans of post-operative re-exploration.

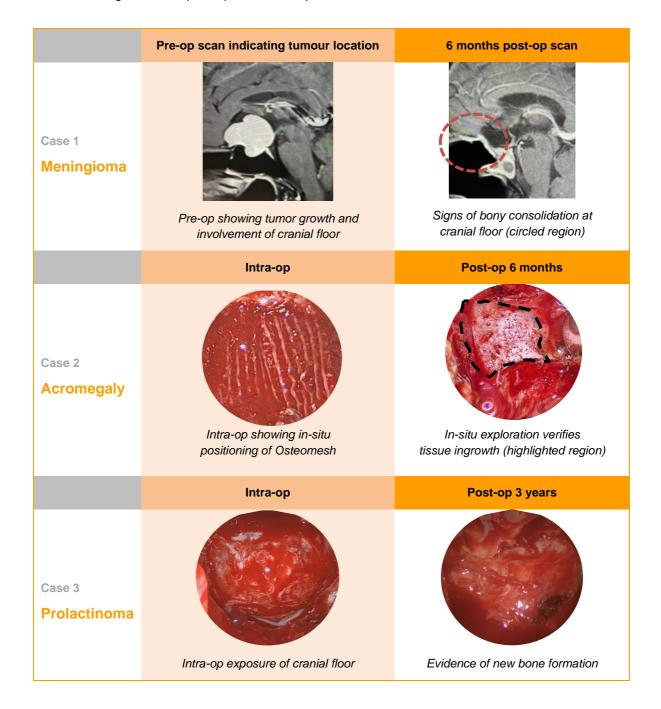



## **Closing remarks**

Osteomesh<sup>®</sup> has shown promise to revolutionize cranial floor repair by being capable of regenerating bone at the cranial floor. It is also flexible enough to be considered in endoscopic approaches.

| Pre | pared | hv  |
|-----|-------|-----|
| 110 | Daieu | DV. |

Dr. Lim Jing

Reviewed by Dr. Chaiyot Siangprasertkij Head of Neurosurgery Division of Neurosurgery, Department of Surgery Taksin Hospital Bangkok Metropolitan Administration Bangkok, Thailand

### For professional use.

CAUTION: See instructions for use for full prescribing information, including indications, contraindications, warnings, and precautions.

Osteopore, Osteopore International, the stylized Osteopore logo, are trademarks of Osteopore International Pte Ltd. © 2019 Osteopore. All rights reserved.

Osteopore International Pte Ltd 2 Tukang Innovation Grove #09-06, JTC MedTech Hub, Singapore 618305

## **References**

- 1. Imola, M.J., V. Sciarretta, and V.L. Schramm, *Skull base reconstruction*. Current Opinion in Otolaryngology & Head and Neck Surgery, 2003. 11(4): p. 282-290.
- 2. Kasemsiri, P., et al., Advantages and limitations of endoscopic endonasal approaches to the skull base. World neurosurgery, 2014. 82(6): p. S12-S21.
- 3. Nassimizadeh, A.K. and C. Coulson, *Complications of Skull Base Surgery*, in *Paediatrics, The Ear, Skull Base*. 2018, CRC Press. p. 1435-1443.
- 4. Wang, E.W., P.A. Gardner, and A.M. Zanation. *International consensus statement on endoscopic skull-base surgery:* executive summary. in *International Forum of Allergy & Rhinology*. 2019. Wiley Online Library.
- 5. Kuan, E.C., et al., *Predictors of short-term morbidity and mortality in open anterior skull base surgery.* The Laryngoscope, 2019. 129(6): p. 1407-1412.
- 6. de Divitiis, O., et al., *Tips and tricks for anterior cranial base reconstruction.* Trends in Reconstructive Neurosurgery, 2017: p. 165-169.
- 7. Kurien, T., R. Pearson, and B. Scammell, *Bone graft substitutes currently available in orthopaedic practice: the evidence for their use.* The bone & joint journal, 2013. 95(5): p. 583-597.
- 8. Rohanizadeh, R., M.V. Swain, and R.S. Mason, *Gelatin sponges (Gelfoam®) as a scaffold for osteoblasts.* Journal of Materials Science: Materials in Medicine, 2008. 19(3): p. 1173-1182.
- 9. El-Fiqi, A., et al., Collagen hydrogels incorporated with surface-aminated mesoporous nanobioactive glass: improvement of physicochemical stability and mechanical properties is effective for hard tissue engineering. Acta biomaterialia, 2013. 9(12): p. 9508-9521.
- 10. Patel, M.R., et al., *How to choose? Endoscopic skull base reconstructive options and limitations.* Skull Base, 2010. 20(06): p. 397-404.
- 11. Hubble, M., Bone grafts. Surgical Technology International, 2002. 10: p. 261-265.
- 12. Calori, G., et al., *The use of bone-graft substitutes in large bone defects: any specific needs?* Injury, 2011. 42: p. S56-S63.
- 13. Moreira-Gonzalez, A., et al., *Clinical outcome in cranioplasty: critical review in long-term follow-up.* Journal of Craniofacial Surgery, 2003. 14(2): p. 144-153.
- 14. Deschler, D.G., et al., Complications of anterior skull base surgery. Skull base surgery, 1996. 6(02): p. 113-118.
- 15. Barone, W.R., S.D. Abramowitch, and P.A. Moalli, *Host Response to Biomaterials for Pelvic Floor Reconstruction*, in *Host Response to Biomaterials*. 2015, Elsevier. p. 375-423.
- 16. Mazzocca, A.D. and A. Lindsay, *Biologics in orthopaedic surgery*. 2018: Elsevier Health Sciences.
- 17. Zein, I., et al., *Fused deposition modeling of novel scaffold architectures for tissue engineering applications.* Biomaterials, 2002. 23(4): p. 1169-1185.

4

18. International, O., Osteomesh In Orbital Floor Reconstruction. 2020: Singapore.